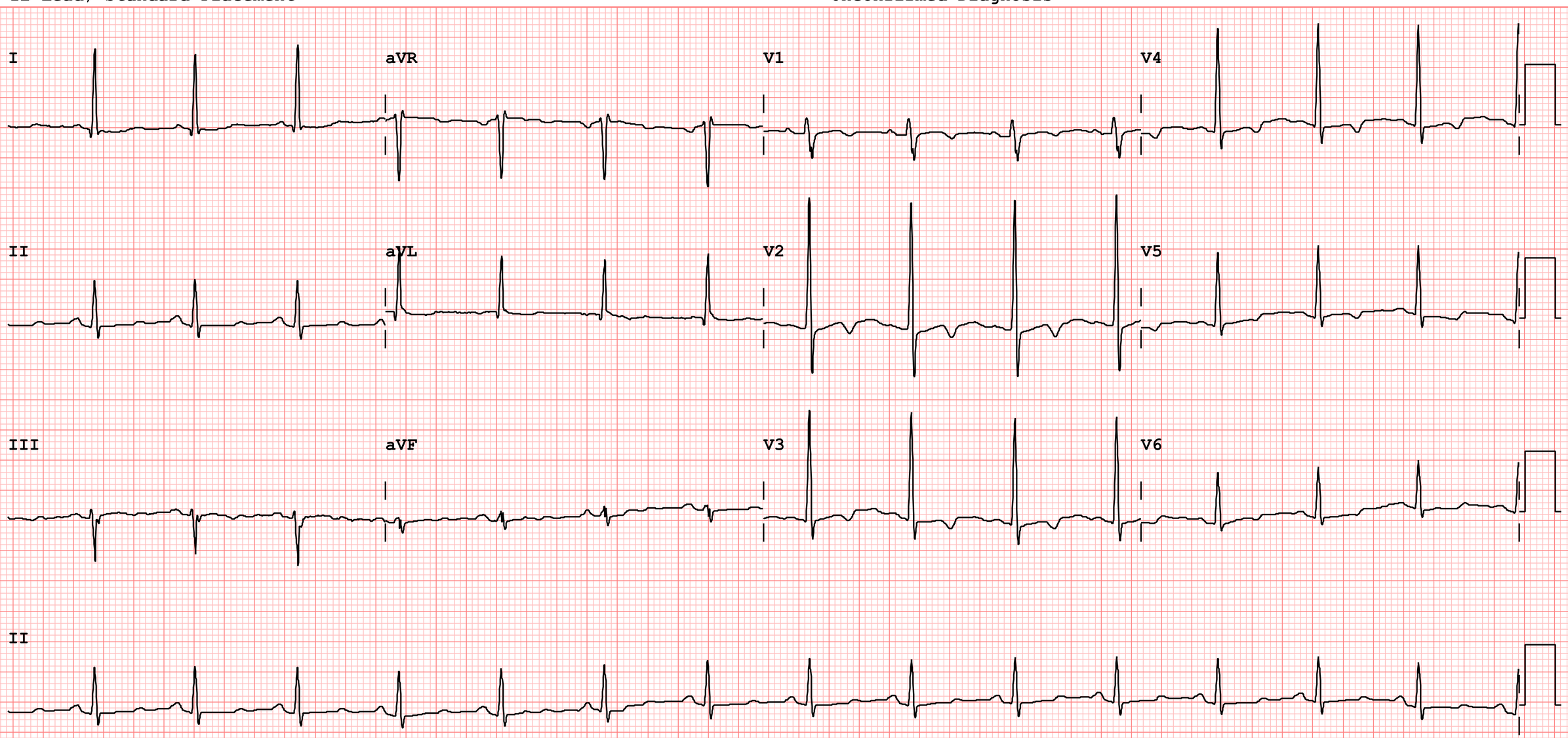
MEESALA KUMARASWAMY 12/07/2024 11:33:35

60 Years Male SRINIVASA HEART CENTRE,HNK,WGL.

Rate	89	. SINUS RHYTHM	normal P axis, V-rate 50- 99
RR	674	. ABNORMAL R-WAVE PROGRESSION, EARLY TRANSITION	QRS area>0 in V2
PR	133	. NONSPECIFIC T ABNRM, ANTEROLATERAL LEADS	T <-0.10mV, I aVL V2-V6
QRSD	87		
QT	343		
QTcB	418		
QTcF	391		
--AXIS--			
P	61		
QRS	3		
T	105		

- ABNORMAL ECG -

12 Lead; Standard Placement Unconfirmed Diagnosis



Device: Speed: 25 mm/sec Limb: 10 mm/mV Chest: 10.0 mm/mV F 60~ 0.15-150 Hz 100B CL P?